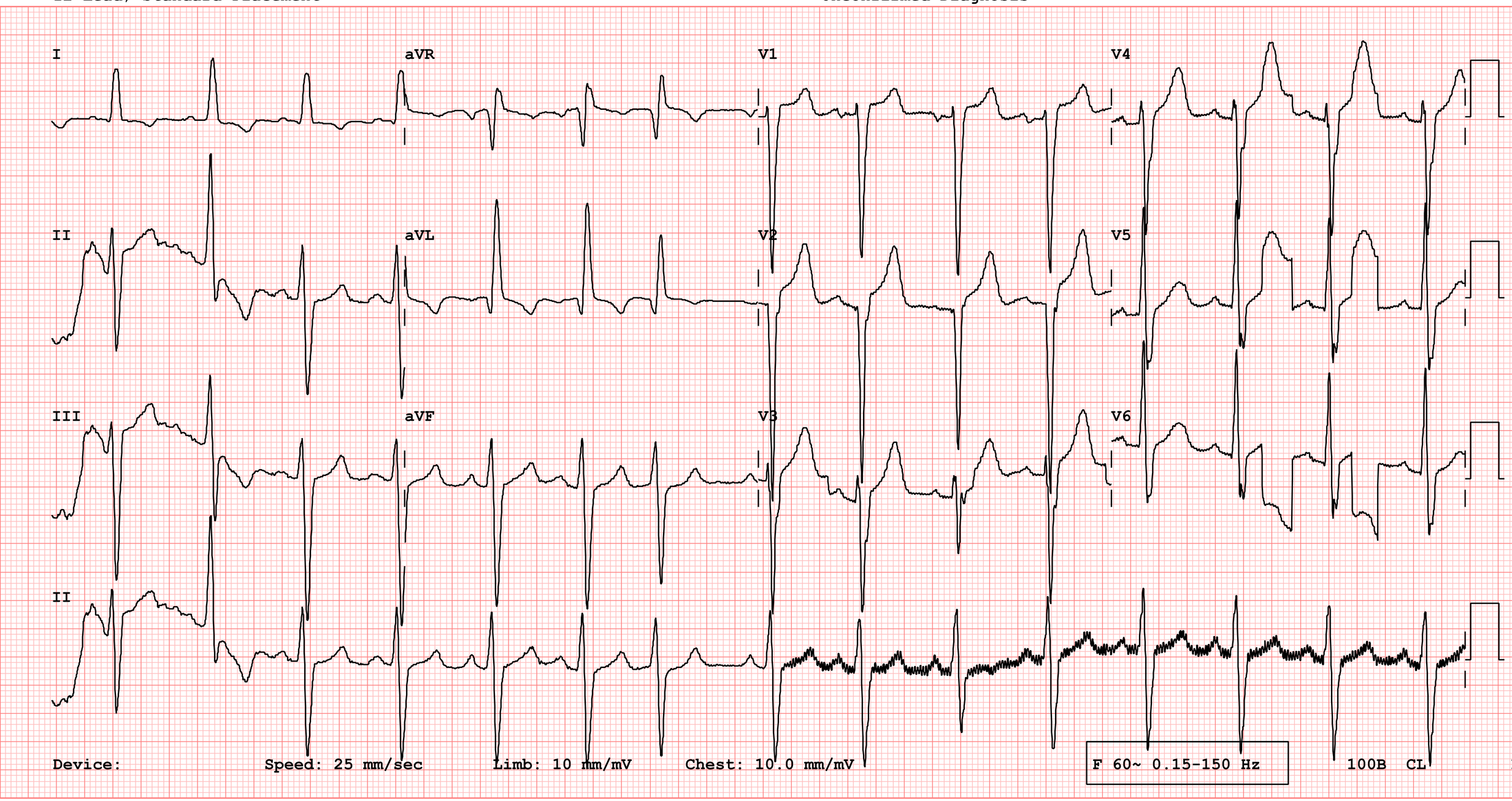
GOLI RAJI REDDY 12/09/2024 11:34:27

60 Years Male SRINIVASA HEART CENTRE,HNK,WGL.

Rate	91	. ATRIAL FIBRILLATION.....V-rate 88- 95, irreg A-activity
RR	659	. VENTRICULAR PREMATURE COMPLEX.....V complex w/ short R-R interval
PR		. LVH WITH IVCD, LAD AND SECONDARY REPOL ABNRM.....multi-criteria, wQRSd, abnr ST-T
QRSD	126	. ST ELEVATION SUGGESTS ACUTE PERICARDITIS.....ST >0.10mV, ant/lat/inf
QT	406	. BORDERLINE PROLONGED QT INTERVAL.....QTc >475mS
QTcB	500	. BASELINE WANDER IN LEAD(S) V2,V6
QTcF	467	
--AXIS--		
P		
QRS	-57	
T	105	

- ABNORMAL ECG -

12 Lead; Standard Placement Unconfirmed Diagnosis



Device: Speed: 25 mm/sec Limb: 10 mm/mV Chest: 10.0 mm/mV F 60~ 0.15-150 Hz 100B CL P?